

Distribution of Hyperpolarized Xenon in the Brain Following Sensory Stimulation: Preliminary MRI Findings

Mary L. Mazzanti¹, Ronn P. Walvick¹, Xin Zhou^{1,2*}, Yanping Sun^{1,3}, Niral Shah¹, Joey Mansour¹, Jessica Gereige¹, Mitchell S. Albert^{1,4*}

1 Department of Radiology, Brigham and Women's Hospital, Harvard Medical School, Boston, Massachusetts, United States of America, **2** Wuhan Center for Magnetic Resonance, State Key Laboratory of Magnetic Resonance and Atomic and Molecular Physics, Wuhan Institute of Physics and Mathematics, Chinese Academy of Sciences, Wuhan, China, **3** Lurie Family Imaging Center, Center for Biomedical Imaging in Oncology, Dana Farber Cancer Institute, Massachusetts, United States of America, **4** Thunder Bay Regional Research Institute, Thunder Bay, Ontario, Canada

Abstract

In hyperpolarized xenon magnetic resonance imaging (HP ¹²⁹Xe MRI), the inhaled spin-1/2 isotope of xenon gas is used to generate the MR signal. Because hyperpolarized xenon is an MR signal source with properties very different from those generated from water-protons, HP ¹²⁹Xe MRI may yield structural and functional information not detectable by conventional proton-based MRI methods. Here we demonstrate the differential distribution of HP ¹²⁹Xe in the cerebral cortex of the rat following a pain stimulus evoked in the animal's forepaw. Areas of higher HP ¹²⁹Xe signal corresponded to those areas previously demonstrated by conventional functional MRI (fMRI) methods as being activated by a forepaw pain stimulus. The percent increase in HP ¹²⁹Xe signal over baseline was 13–28%, and was detectable with a single set of pre and post stimulus images. Recent innovations in the production of highly polarized ¹²⁹Xe should make feasible the emergence of HP ¹²⁹Xe MRI as a viable adjunct method to conventional MRI for the study of brain function and disease.

Citation: Mazzanti ML, Walvick RP, Zhou X, Sun Y, Shah N, et al. (2011) Distribution of Hyperpolarized Xenon in the Brain Following Sensory Stimulation: Preliminary MRI Findings. PLoS ONE 6(7): e21607. doi:10.1371/journal.pone.0021607

Editor: Martin W. Brechbiel, National Institute of Health, United States of America

Received: January 6, 2011; **Accepted:** June 3, 2011; **Published:** July 15, 2011

Copyright: © 2011 Mazzanti et al. This is an open-access article distributed under the terms of the Creative Commons Attribution License, which permits unrestricted use, distribution, and reproduction in any medium, provided the original author and source are credited.

Funding: Amersham Health Inc., provided funding for this study. The funder had no role in study design, data collection and analysis, decision to publish, or preparation of the manuscript.

Competing Interests: The authors have the following conflicts: funding from Amersham Health Inc.; however this does not alter the authors' adherence to all the PLoS ONE policies on sharing data and materials, as detailed online in the guide for authors at <http://www.plosone.org/static/policies.action#sharing>.

* E-mail: albertmi@tbh.net (MSA); xinzhou@wipm.ac.cn (XZ)

Introduction

Although not inherent to biological tissue, the spin 1/2 nucleus of the isotope of xenon (¹²⁹Xe) is made detectable by magnetic resonance spectroscopy (MRS) and MRI in animals and humans by prior *ex-vivo* hyperpolarization of ¹²⁹Xe through spin-exchange optical pumping which increases its magnetization by up to five orders of magnitude [1,2]. Although the resulting *in vivo* signal to noise ratio (SNR) of the HP ¹²⁹Xe signal is not as great as the signal produced by protons in conventional MRI, HP ¹²⁹Xe has several unique characteristics which may endow it with advantages in some imaging applications [3], including brain imaging [4]. The nuclear magnetic resonance frequency range (chemical shift) of HP ¹²⁹Xe *in vivo* is large compared to protons (200 ppm vs. 5 ppm respectively) and is also substantially affected by the local chemical environment, providing a means to detect localized physiological changes and biochemical binding events [3–5]. In particular, the chemical shift experienced by ¹²⁹Xe in the presence of oxygen (O₂) is substantial [6,7] and may offer a means to image changes in tissue O₂ concentration that result from changes in neuronal activity. Xenon is also an ideal perfusion tracer [8] and inhaled non-radioactive xenon gas has been used to detect disease induced alterations in cerebral blood flow with high anatomical specificity [9]. Because xenon is not intrinsic to biological tissue, HP ¹²⁹Xe produces virtually no background signal, which, in turn, results in high contrast HP ¹²⁹Xe MR images [10]. Lastly, HP ¹²⁹Xe MRI may be beneficial for imaging patients with brain disease or trauma as

evidenced by recent findings showing xenon exerts neuroprotective effects against neurotoxic and ischemic damage [11].

Despite these advantages, imaging HP ¹²⁹Xe still faces considerable obstacles owing to the reduction of ¹²⁹Xe T₁ in the presence of paramagnetic species such as oxygen and blood, and the competing timescale presented by vascular delivery, both of which occur on the order of 10 to 20 seconds [12]. In addition, the obtainable SNR of the ¹²⁹Xe signal in tissues is ultimately limited by the initial level of hyperpolarization obtained *ex vivo* by spin-exchange optical pumping. While improvements in spin-exchange optical pumping techniques [13] and HP ¹²⁹Xe bio-carriers [14,15] promises to overcome these limitations, the demonstrated usefulness of HP ¹²⁹Xe imaging has remained lacking. Here we show preliminary results mapping changes in the distribution of HP ¹²⁹Xe in the brain following a well-defined fMRI paradigm. Although spatial and temporal resolution was coarse in these preliminary studies, brain areas showing significantly increased HP ¹²⁹Xe signal after a pain stimulus were delineated and found to be the same as those observed using conventional fMRI methods. These results demonstrate that despite low SNR and other limitations, HP ¹²⁹Xe MRI may be useful in detecting physiologically relevant information in the brain.

Methods

Hyperpolarized ¹²⁹Xe Generation System

In spin exchange optical pumping, the element rubidium (Rb) is used to transfer the angular momentum from laser light to the

noble gas nuclei of ^{129}Xe (Happer et al). In this way, large non-equilibrium nuclear spin polarizations can be created. A commercially built hyperpolarized ^{129}Xe gas flow-through system (IGLXE.2000, Amersham Health, Durham, NC) was employed in these studies. Prior to optical pumping, the pumping cell was evacuated to 10^{-8} torr by means of a vacuum-pump system so as to prevent residual oxygen from rapidly depolarizing the HP ^{129}Xe gas. An initial gas mixture of natural abundance 1% xenon, 10% nitrogen, and 89% helium was introduced into the glass optical cell via a manifold system. After flowing past a zirconium getter for purification, the gas stream entered the pumping chamber through a Chemglass needle-valve stopcock where polarization occurred at ~ 5 atm. The light from a 60 watt diode laser (Coherent Inc. Santa Clara, CA) was circularly polarized using a quarter wave plate and directed into the optical pumping chamber permeated by a magnetic field (20–30 G). Once polarized, approximately one liter of HP ^{129}Xe was cryogenically extracted into a holding cell at 77°K, then expanded into a Tedlar bag (Jenson Inert Products, Coral Springs, FL) which was immediately attached to a home-built programmable xenon gas animal delivery system designed for minimal loss of polarization [16]. Polarization of the gas was tested on a calibration system and was routinely found to be between 8% and 11%.

Delivery of HP ^{129}Xe to target tissue

The Harvard Medical Area Standing Committee on Animals has approved all animal procedures (IACUC protocol 03491). Male Sprague-Dawley rats weighing between 200–250 g were initially anaesthetized with an i.p. injection of a ketamine (24 mg/kg) and xylazine (6 mg/kg), and a tracheostomy was performed whereby the airway was catheterized with a 14-gauge, 35 mm catheter. During surgery, the animal's body temperature was maintained at 37°C using a heating pad. The animal was then placed on an animal respirator (SAR 830 AP, CWE Inc., Ardmore, PA, controlled via computer software (LabView, National Inst.) and ventilated with 97% O_2 at 40 breaths per min with a 400 ms inspiration period, a 250 ms breath-hold period, an 850 ms expiration period, and an inter-breath interval of 1.5 s. A tidal volume of 3 ml was supplied for each breath. 3% isoflurane was added to the O_2 prior to its delivery to the animal in order to maintain anaesthesia throughout the imaging procedure. During imaging, the animal's body temperature was recorded with a rectal probe (SA Instruments, Stony Brook, NY) and maintained at $37.5 \pm 0.5^\circ\text{C}$ with an MRI compatible heating pad (T/Pad and T/Pump, Gaymar Institute, Kent Scientific, Litchfield, CT, USA).

Immediately prior to the acquisition of CSI images, the animal was ventilated with alternate breaths of 100% HP ^{129}Xe and 98% O_2 : 2% isoflurane. The breath-hold period during the delivery of each HP ^{129}Xe breath was 2 seconds. All gases including HP ^{129}Xe were delivered to the animal through a home-built delivery system.

Image acquisition

Imaging was performed on a 4.7 T/33 cm bore Bruker Biospec Advance MRI system controlled by a console running ParaVision software. A dual frequency coil (Figure 1) was used which combined a Helmholtz pair proton coil (transmit and receive, 200 MHz) nested on a single loop Xe coil (transmit and receive, 55.35 MHz) (Clinical MR Solutions, Brookfield, WI). This coil architecture allowed proton and ^{129}Xe images to be acquired sequentially while maintaining exact co-registration (Clinical MR Solutions, Brookfield, WI). The two coils were intrinsically decoupled. 1 mm coronal multi-slice proton images through the rat brain were acquired with a fast spin echo sequence (RARE),



Figure 1. RF coil used for image acquisition. The dual frequency coil combines a Helmholtz pair proton coil (transmit and receive, 200 MHz) nested on a single loop ^{129}Xe coil (transmit and receive, 55.35 MHz). This coil architecture allowed proton and ^{129}Xe images to be acquired sequentially while maintaining exact co-registration (Clinical MR Solutions, Brookfield, WI). The two coils were intrinsically decoupled.

doi:10.1371/journal.pone.0021607.g001

with TE = 7 ms, TR = 2500 ms, matrix size 128×128, FOV of 25 mm, and 4 averages, during which time (approximately 10 minutes) the animal was ventilated with O_2 : isoflurane. HP ^{129}Xe was administered using alternate breaths of ^{129}Xe (100%) and the O_2 :isoflurane mixture (98%:2%). The rise time of the HP ^{129}Xe signal in the brain was monitored by the acquisition of the xenon spectral peak evoked by radio-frequency pulses (RF pulse 55.464 kHz, pulse angle 13° , pulse width 85 μs , acquisition points 1024, spectral width 10 kHz, TR 5 sec, no slice selection) and the maximal, steady-state ^{129}Xe brain signal occurred within 15 seconds of the start of ventilation with HP ^{129}Xe . In one additional animal, an HP ^{129}Xe spectrum was acquired with a pulse angle of 90° , and 50 averages. After verification of the xenon signal in the brain, a baseline ^{129}Xe chemical shift image (CSI) was acquired that was centred in the plane corresponding to the proton reference image. A 2D CSI sequence was used with 16 and 32 phase encoding steps in the x and y dimensions, respectively, a FOV of 25 mm, a slice thickness of 2.25 or 5 mm, a phase gradient duration of 500 μs , a flip angle of 13° , a TR of 500 ms, 256 acquisition points, and one average. Spatial resolution along the x axis was 1.56 mm, and along the y axis was 0.78 mm. Total scan time was 4 min., 16 sec. Because the low flip angle used for CSI acquisition insured minimal loss of HP ^{129}Xe signal due to RF destruction, and the relatively long TR allowed continuous delivery of HP ^{129}Xe to the tissue, a steady-state concentration of HP ^{129}Xe was maintained in the brain thereby insuring constant signal intensity across k-space. K-space data were zero-filled to yield a linear reconstructed image of 128×128 pixels. In a subset of animals (n = 3) the animal's left forepaw was injected with a vehicle solution during baseline. Following acquisition of the baseline CSI image, the animal was ventilated for 10 minutes with O_2 : isoflurane to allow for complete clearance of ^{129}Xe magnetization from the brain. Next, the chemical irritant capsaicin (20 μl of 3 mg/ml) was injected into the animal's right forepaw (n = 6), and a second CSI was acquired.

Image post-processing and statistical analysis

Two dimensional ^{129}Xe CSI images with a matrix size of 16×32, were reconstructed using commercial software (ParaVision, Bruker Biospin, Billerica MA), where the magnitude of the signal in each pixel was calculated from the integration of the

spectral peak. The goal of CSI is to generate separate images for each spectral peak sampled. Because the 2D CSI sequence used in this study acquired 256 points for each phase encoding step, it resulted in 128 images corresponding to the 128 spectral frequencies sampled. Consistent with previous reports, only the main spectral peak occurring at 194.7 ppm was sufficient in SNR to be used for image generation, and therefore only those images corresponding to that spectral frequency were further processed. Thus resulting images reflect the spatial localization of this primary peak, and show ^{129}Xe pixel intensity in units of SNR.

In order to map ^{129}Xe pixel intensities to anatomical locations in the brain, the 2D ^{129}Xe CSI images were resized using interpolation (Image J, NIH) to match the matrix size of the corresponding proton reference image (128×128) from the same animal. Because both the ^{129}Xe and ^1H signals are taken with the same coil, there was no movement of the anesthetized animal between acquisition of the two images, which allowed exact registration of the two images when reconstructed in this fashion. In order to align ^{129}Xe images for computing statistics, the corresponding proton reference images from each animal ($n = 6$) were manually aligned using a rigid-body transformation without spatial interpolation using QuickVol II software (<http://www.quickvol.com>), and the alignment parameters used for each ^1H image were then applied to the ^{129}Xe image from the same animal.

To visually assess changes in ^{129}Xe signal intensity after the injection of capsaicin in individual animals, anatomical maps of ^{129}Xe signal intensity were generated by assigning a colour look up table with 255 discrete brightness values to the original images, and these were presented as colour overlays on the corresponding proton reference image. In order to show the pattern of highest signal changes, only signals over a designated SNR were shown. Additionally, for aesthetic reasons, signal originating outside the boundaries of the surface coil were removed from the final images by using a mask.

The distribution of HP ^{129}Xe signal during baseline and after injection of capsaicin was statistically assessed using an analysis of covariance (ANCOVA) [17]. Regions of interest (ROIs) were drawn around the boundaries of anatomically discrete areas of the brain using image processing software (Image J, NIH). The boundaries of the anatomical areas were delineated by tracing the borders of a standard rat stereotaxic atlas [18] which was overlaid on the HP ^{129}Xe image. ROIs were chosen on the basis of previously reported findings which show that specific brain regions are consistently activated after the application of a pain stimulus to the rat forepaw [19–24] and these areas were designated as ‘pain-areas’. An equal number of ROIs were chosen in other areas of the brain (lateral and medial septum, piriform cortex, and insular cortex) and designated as ‘non-pain areas’. Measurements from ROIs were normalized by dividing the raw ^{129}Xe pixel intensity value by the RMS of the random noise value measured outside the brain for each image, yielding an HP ^{129}Xe SNR value for each ROI [10]. In the statistical analysis, pain areas were submitted as dependent variables while non-pain areas acted as the covariate to account for global physiological changes such as heart rate and blood pressure that may affect the ^{129}Xe signal [17]. A comparison of HP ^{129}Xe signal in the two baseline conditions (saline versus no saline injection) found no significant differences between the groups and these two groups were combined to form one control group ($n = 6$) for further analysis.

Results

In this study HP ^{129}Xe MRI was performed in rats to investigate the distribution of the HP ^{129}Xe signal following a well-established

paradigm for producing anatomically localized neuronal activity. Six rats were intubated and connected to a ventilator that controlled the delivery of oxygen and HP ^{129}Xe gas. High-resolution proton images were taken of the rat head to provide an anatomical reference for HP ^{129}Xe images. A robust HP ^{129}Xe spectroscopic signal (average SNR of 13.21 ± 2.92) with one primary peak at 194.7 ppm developed within 15 seconds of the start of ventilation with HP ^{129}Xe . In order to more easily visualize smaller HP ^{129}Xe spectroscopic peaks, a spectrum was acquired with 50 averages, resulting in a SNR of 476 for the primary peak at 194.7 ppm, and revealing four additional peaks at 209.5, 197.8, 191.6, and 189.0 ppm (Figure 2). The T_2^* of the primary peak was 5.42 ± 0.3 ms at 4.7T.

In order to determine the extent of HP ^{129}Xe distribution throughout the rat brain, a magnetic resonance spectroscopic (MRS) image was acquired of the primary peak during administration of HP ^{129}Xe (Figure 3). The four smaller resonances did not have sufficient SNR to produce spectroscopic images. Figure 3a shows an HP ^{129}Xe image taken in the axial plane. Addition of a colour look-up table (Figure 3b) aided in visually delineating areas of low and high SNR. Figure 3c show a 1 mm proton slice in which the olfactory bulbs and cerebellum are visible. Overlay of the HP ^{129}Xe spectroscopic image onto the proton reference image (Figure 3d) revealed that the steady-state HP ^{129}Xe signal originated from within the brain tissue and further demonstrated a pattern of HP ^{129}Xe distribution throughout the brain with varying signal intensity in different brain regions.

In order to evaluate the distribution of HP ^{129}Xe in brain following an external sensory stimulus, we acquired MRS images before and after a pain producing stimulus that has a well-defined functional response that can be measured using traditional fMRI techniques. A baseline HP ^{129}Xe spectroscopic image was acquired from a coronal slice centered at the level of the anatomical reference slice (Figure 4, left panel). Three of the six animals studied received a vehicle injection (saline) to the left forepaw immediately prior to the acquisition of the baseline image. 10 minutes after acquisition of the baseline HP ^{129}Xe MRS, the animal's right forepaw was injected with the chemical irritant capsaicin (20 μl of 3 mg/ml), and a second HP ^{129}Xe spectroscopic image was acquired.

Responses from three individual animals are shown in Figure 4. Whereas baseline images showed some HP ^{129}Xe signal intensity in cortical and sub-cortical brain regions (Figure 4, left panel), images acquired following administration of capsaicin showed both higher HP ^{129}Xe signal intensity and an increased area of distribution within the brain (Figure 4, right panel). Superimposition of a rat brain atlas (Figure 4a, [18] revealed that areas of HP ^{129}Xe signal increase occurred both bilaterally and contralaterally in areas of the brain known to be involved in the processing of forepaw pain information, including the anterior cingulate and somatosensory cortices. Increases for four discrete brain regions are shown in Table 1. Increases were also seen in subcortical regions such as the striatum. ANCOVA analysis of discrete ‘‘pain area’’ ROIs (Figure 5) for six animals resulted in a statistically significant increase for HP ^{129}Xe signal in the contralateral anterior cingulate cortex ($28.1\% \pm 13.5\%$, $p = 0.045$). An increase in HP ^{129}Xe signal was also seen in the contralateral primary somatosensory cortex ($22.16 \pm 10.28\%$, $p = 0.055$) and the contralateral secondary somatosensory cortex ($13.16\% \pm 19.36\%$, $p = 0.7$), although the later did not reach our *a priori* level of significance. In order to determine if the capsaicin caused changes in heart rate or blood oxygen saturation, these variables were measured at five time points during the acquisition of CSI data in

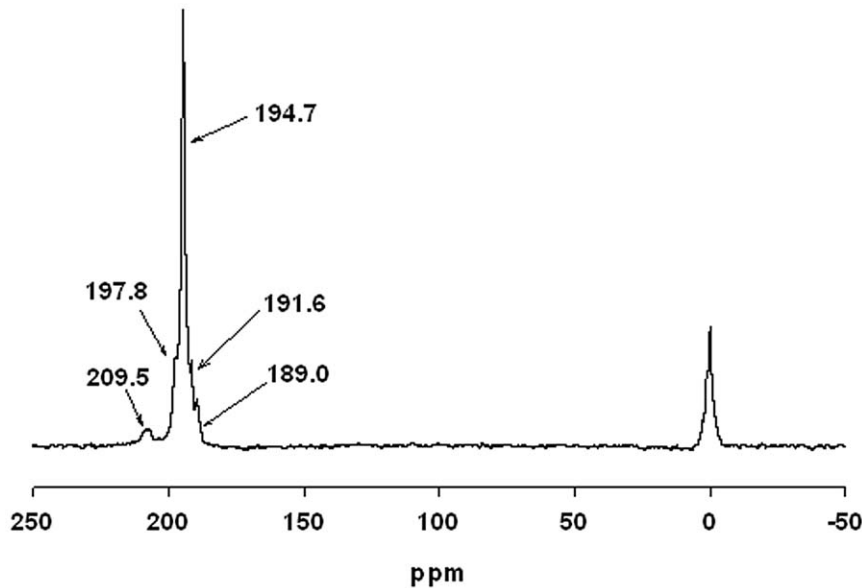

Figure 2. HP ^{129}Xe spectrum obtained from rat brain *in vivo* after the administration of HP ^{129}Xe gas. The spectrum was acquired from 50 averages using an RF pulse with a flip angle of 90° , and a frequency of 55.477 MHz. At least four separate peaks are discernable, the largest of which occurs at 194.7 ppm downfield from the HP ^{129}Xe gas peak at 0 ppm. The SNR of the largest peak is 476. doi:10.1371/journal.pone.0021607.g002

three animals (Table 2). A slight elevation in heart rate (HR) was observed after the injection of capsaicin (439.33 ± 113.43 vs. a baseline value of 356.46 ± 92.04) and was significant (repeated measures ANOVA, $p < 0.5$). There were no significant changes in blood oxygen saturation after the administration of capsaicin.

Discussion

In this study we observed the distribution of HP ^{129}Xe in the rat brain following a well characterized paradigm for evoking anatomically localized activity in the rat brain [19–24] to test the capability of HP ^{129}Xe MRI to map these changes. The hypothesis that HP ^{129}Xe distribution in the brain may follow a pattern similar to brain activity is based on the well established role

of HP ^{129}Xe as a perfusion tracer [8], and on the established link (albeit non-linear) between brain activity and blood flow [24–26].

Our results show that the HP ^{129}Xe signal was increased in many areas of the brain following a pain stimulus and that these areas coincide with those previously found to be activated using conventional BOLD and perfusion based MRI methods. Increases in HP ^{129}Xe signal were observed in the primary somatosensory cortex and cingulate cortex contralateral to the forepaw injected, consistent with the activation pattern seen using conventional proton fMRI [19]. HP ^{129}Xe signal was also observed in subcortical regions and is consistent with the findings of Governo, et al., [27]. These results suggest that HP ^{129}Xe MRI is an imaging modality that may be useful for obtaining physiologically relevant information from the brain, and moreover, that HP ^{129}Xe MRI could be developed to provide an alternative means of measuring brain activity with MRI.

Direct comparison of HP ^{129}Xe MRI to conventional methods using BOLD and measures of perfusion such as ASL are not meaningful at this time because of the substantial differences between the robustness of the two techniques, and because the underlying mechanisms which determine the distribution of HP ^{129}Xe in brain are not fully understood at this time. Because the SNR obtainable with conventional ^1H MRI is roughly 20 times higher than that obtainable with HP ^{129}Xe in this study, the temporal and spatial resolutions obtainable with conventional ^1H fMRI are not yet obtainable with HP ^{129}Xe . Here we obtained a spatial and temporal resolution of $1.56 \times 0.78 \times 5 = 6.08 \text{ mm}^3$ and 4 min 16 sec respectively, whereas ^1H fMRI has been used to measure brain activity evoked with this paradigm with a spatial resolution of 0.125 mm^3 and a temporal resolution of 50s [28].

The somewhat variable response seen from each animal in our preliminary results may represent a confluence of many factors. The stimulus used to induce a pain response is subject to administration variability. More traditional and controllable pain stimuli were inappropriate for this experiment due to the need for a long duration response to accommodate the xenon imaging time. This is potentially complicated by a variable response of each

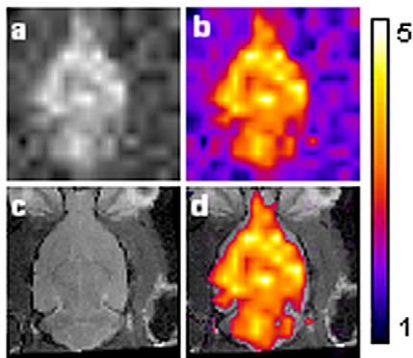

Figure 3. HP ^{129}Xe distribution in the rat brain. (3a) HP ^{129}Xe CSI image acquired with a 2D CSI pulse sequence from rat head under normal breathing conditions (slice thickness 10 mm). (3b) same image with false color applied. Warmer colors indicate increased HP ^{129}Xe signal intensity. (3c) Proton MRI of a rat head showing a 1 mm coronal slice through the brain acquired with a RARE pulse sequence. (3d) Proton image shown with overlay of HP ^{129}Xe MRI, in which only HP ^{129}Xe signal with an SNR above 2 are shown. FOV was 25 mm. doi:10.1371/journal.pone.0021607.g003

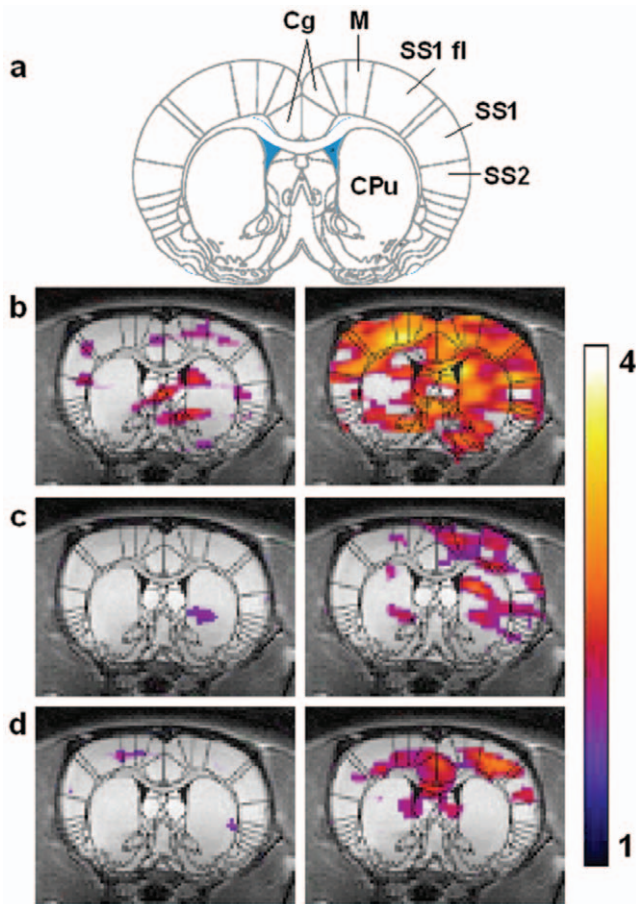

Figure 4. HP ^{129}Xe fMRI data from three animals. The HP ^{129}Xe signal is shown as a false colour overlay on the corresponding 1 mm thick coronal proton reference image taken from the same animal. The left panel shows HP ^{129}Xe signal intensity during baseline and the right panel shows HP ^{129}Xe signal intensity after injection of capsaicin 20 μl (3 mg/ml) into the right forepaw. Colour scale represents SNR and only signal with SNR above 2 are shown. Superimposition of a rat brain atlas (18) demarcates specific areas of the brain: cingulate cortex (Cg), motor cortex (M), primary somatosensory cortex and SS1 forelimb region (SS1 and SS1 fl), secondary somatosensory cortex (SS2), and striatum (CPu). doi:10.1371/journal.pone.0021607.g004

animal to anesthesia which may play a role in modulating the neuro response to the stimulus. Further, xenon polarization has been known to vary from experiment to experiment. Higher

Table 1. Percent HP ^{129}Xe signal change in four brain regions*.

	Cingulate	SS1 fl	SS1	SS2
A1	76.72	6.19	16.45	12.33
A2	40.70	42.69	27.65	5.05
A3	31.37	112.59	67.93	-14.07
A4	-26.07	-15.06	0.44	106.17
A5	23.23	-9.31	0.32	-24.77
A6	22.82	24.87	21.71	4.32

*Measured from regions of interest (ROIs) in hemisphere contralateral to pain stimulus.

doi:10.1371/journal.pone.0021607.t001

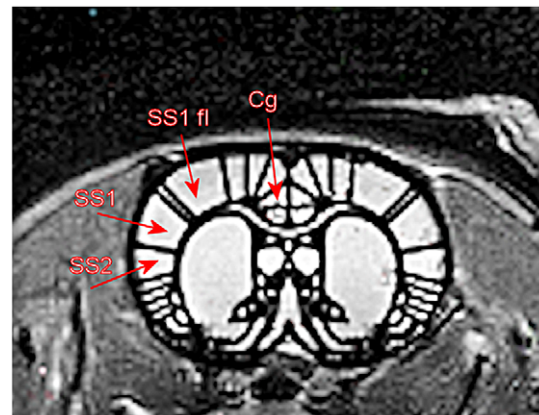

Figure 5. Superimposition of a rat brain atlas [18] showing four regions of interest (ROIs) analyzed for changes in HP ^{129}Xe signal following forepaw stimulation, including cingulate cortex (Cg), primary somatosensory cortex and SS1 forelimb region (SS1 and SS1 fl), and secondary somatosensory cortex (SS2). doi:10.1371/journal.pone.0021607.g005

polarization will directly lead to higher Xenon SNR in the brain. Avenues for improvement in the HP ^{129}Xe SNR *in vivo* include new methods of producing more highly polarized gas [13] and development of biocompatible lipid carriers which can lengthen the T_1 and T_2 relaxation time of HP ^{129}Xe [15,29,30]. Another three fold increase in SNR can be obtained by using xenon which is isotopically enriched to 80–90% ^{129}Xe . The impact of increasing levels of ^{129}Xe polarization alone should lead to large improvements in signal, as the SNR of the signal *in vivo* is directly proportional to the level of gas polarization. Whereas the present results were obtained with ^{129}Xe polarization levels of about 8 to 11%, polarization of up to 60% is now possible, and thus as much as a five fold increase in SNR obtained in this study is expected to be achievable. Furthermore, three - fold increases in ^{129}Xe T_1 and T_2 relaxation times have been obtained by dissolving HP ^{129}Xe into biocompatible carriers [15,29,30]. Such increase allow more time for HP ^{129}Xe signal to reach the brain and be sampled and as such should also allow for substantial increases in SNR *in vivo* and for the implementation of conventional fast pulse sequences as evidenced by Duhamel and colleagues [14]. An additional factor affecting the HP ^{129}Xe SNR *in vivo* is the O_2 concentration in the breathing gas mixture. While lowering the concentration of O_2 in the breathing gas mixture will prolong the T_1 of ^{129}Xe in the gas

Table 2. Vital Signs Data (N = 3).

Baseline	Capsaicin									
	TP1	TP2	TP3	TP4	TP5	TP6	TP7	TP8	TP9	TP10
Heart Rate (beats/min)										
A1	336	344	344	345	346	332	435	443	432	432
A2	379	377	374	375	374	420	414	430	433	440
A3	356	353	355	333	356	449	497	497	483	453
Oxygen Saturation (%)										
A1	98	100	98	99	99	98	97	99	100	100
A2	92	92	92	92	92	94	94	93	94	93
A3	99	98	99	99	99	99	99	99	99	99

doi:10.1371/journal.pone.0021607.t002

phase in the lungs, it also decreases the concentration of O₂ in the blood (transporting the xenon from the lungs to the brain) which paradoxically, actually shortens the T₁ in the blood. Thus the concentration of O₂ in the breathing gas mixture must be chosen carefully. In this study, we chose to use a relatively high O₂ concentration in the breathing mixture in order to insure the animal maintained a high oxygen saturation value, since ventilating the animal on room air drops the O₂ sat to unhealthy levels. Pilot studies performed by our group (unpublished) suggest that the overall effect of the O₂ concentration in the gas versus dissolved phase can be measured empirically, and that such measurements should enable the optimization of the HP ¹²⁹Xe T₁ *in vivo*.

In spite of the as yet unrefined nature of this imaging modality, our results indicate that HP ¹²⁹Xe MRI may have use as a probe for brain physiology and function. Because xenon is not inherent in the body, the substantial challenges resulting from high background signal in ¹H fMRI may be somewhat reduced. Extracting meaningful data from ¹H fMRI experiments is labour intensive, and requires a large number of subjects and image acquisitions. Extensive image post-processing is required and the influence that different post-processing steps play on the final data set achieved is actively debated. Conversely, HP ¹²⁹Xe MRI showed patterns of brain activation consistent with those obtained using H fMRI, using only a single set of images (one baseline and one post stimulus image) obtained from six animals. The magnitude of the signal difference between baseline and stimulus conditions for HP ¹²⁹Xe (13–28%) was comparable to differences typically obtained with conventional BOLD fMRI (2 to 29%) [20–23] using a rat forepaw activation paradigm.

The magnitude of single increases reported here may be a slight underestimate of those ultimately obtainable using HP ¹²⁹Xe fMRI. This is because a slight *decrease* of the signal in the second image is expected due to the occurrence of some T₁ relaxation of the hyperpolarized xenon in the tedlar bag reservoir during the time interval between the baseline and capsaicin-activated images. However because this time interval is short compared to the T₁ of HP ¹²⁹Xe in the tedlar bag (10 minutes versus a T₁ of 1.5 hours), signal loss in the second image due to T₁ relaxation should be relatively small (~10%), and thus the signal increases reported here are not likely to be a gross underestimate of the true increase evoked by capsaicin. While the slight increase in heart rate occurring after capsaicin injection may have resulted in increased delivery of HP ¹²⁹Xe to the brain, this increase is presumed to be global, and therefore unlikely to account for anatomically localized increases in HP ¹²⁹Xe distribution in the brain. Furthermore, global changes affecting the HP ¹²⁹Xe signal can be accounted for statistically with the use of ANCOVA [17].

Although xenon's anaesthetic properties could complicate fMRI studies, it is likely that with highly polarized gas [13,31], and/or the use of isotopically enriched ¹²⁹Xe, imaging will be feasible with concentrations of 40% or less. In contrast, a minimum alveolar concentration of 71% must be reached in humans to induce full anaesthesia [32,33], whereas lower concentrations (28–35%) used in computerized tomography (CT) produce only slight alterations in sensorium which most patients report as pleasant [34]. It has been shown that functional brain activation evoked during visual stimulation is not significantly altered by the inhalation of 33% Xe [34]. Nevertheless, delineating the effects of even low concentrations of xenon on overall brain metabolism and function will be important for the correct interpretation of HP ¹²⁹Xe fMRI data. A recent study by Laitio et al. [35] showed that administration of xenon (63%) in humans decreased rCBF in the cerebellum, thalamus, and cortical areas, while increasing rCBF in white matter and in parts of the precentral and postcentral gyri. Based on work by

Rex et al. [36] showing that xenon administration is followed by a global reduction in regional cerebral glucose metabolism, Laitio and colleagues speculated that reductions in rCBF may stem from the reduced activity, thus metabolism, of anesthetized brain cells.

The exact mechanism whereby HP ¹²⁹Xe maps areas of increased neuronal activity is unknown, but likely results from increases in blood flow and blood volume, and/or tissue O₂ content evoked by neuronal activity. Xenon is an ideal perfusion tracer [8] and HP ¹²⁹Xe has been used to obtain absolute measures of rCBF in rat brain [37] with a spatial and temporal resolution of 1.3 mm and 1 second, respectively. Thus fMRI based solely on measures of rCBF by HP ¹²⁹Xe may prove to be a highly quantitative and accurate method for studying brain functional activation, given that changes in rCBF are highly correlated, both spatial and temporal, to the activity of neurons [24–26]. Implementation of this approach in large scale studies should become possible with greater access to highly polarized gas and the design of new biocompatible HP ¹²⁹Xe carrier agents.

The identity of the primary ¹²⁹Xe spectral peak from the brain was not unequivocally identified in this study, but its resonance frequency at 195 ppm is in agreement to previous reports of HP ¹²⁹Xe dissolved in brain tissue [10,38]. The designation of this peak to grey matter [39] is consistent with the wide-spread distribution of HP ¹²⁹Xe in the brain (Figure 3) and the predominance of grey matter to white matter in the rat brain. Our results are also in excellent agreement to previous studies which have shown four addition resonance frequencies measured from rat brain at 210, 198, 192 and 189 ppm [10,38]. The resonances at 210 and 189 ppm are believed to arise from blood and non-brain tissue, respectively.

In addition to enabling novel fMRI studies, HP ¹²⁹Xe might also serve as an adjunct to conventional MRI and MRS in the detection of brain disease. MRI is increasing being used as a primary diagnostic test for stroke. As an ideal perfusion tracer, HP ¹²⁹Xe MRI may be useful for detecting altered cerebral blood flow in neurovascular disease and stroke, without the need for administration of contrast agent which carries the risk, albeit low, of toxicity. Furthermore, because xenon is neuroprotective, HP ¹²⁹Xe MRI might allow diagnostic information to be obtained while saving vulnerable brain tissue in these patients [11]. Other characteristics of HP ¹²⁹Xe may also prove useful in brain imaging such as its differential solubility in white and grey matter (partition coefficient λ , 1.4 vs. 0.6 respectively [28] which may provide a means of generating contrast between these tissues. The relaxation time constants (T₁ and T₂) of HP ¹²⁹Xe can be markedly different in different tissues, and thus can be used to generate soft tissue contrast by T₁ and T₂ weighting [40].

The recent development of HP ¹²⁹Xe as a specific reporter of biomolecules and ligand-receptor binding [3,5] further adds to the myriad of possibilities for the use of HP ¹²⁹Xe MRI in disease targeted imaging. Continued development of HP ¹²⁹Xe MRI [41] should render it a valuable adjunct imaging technique capable of revealing additional structural, chemical, and functional information from magnetic resonance studies of the brain.

Acknowledgments

The authors wish to thank Mark Mattingly and Robert Rycyna for technical support, and Karl F. Schmidt, Dilip Balamore and Feng Luo for useful discussions. We also thank Mr. Ralph Hashoian (Clinical MR Solutions, LLC, Brookfield, WI) for providing the rat MR transmit/receive coil.

Author Contributions

Conceived and designed the experiments: MLM MSA XZ YS. Performed the experiments: MLM RPW XZ YS. Analyzed the data: MLM RPW XZ. Wrote the paper: MLM RPW MSA XZ.

References

- Happer W, Miron E, Schaefer S, Schreiber D, van Wijngaarden WA, et al. (1984) Polarization of the nuclear spins of noble-gas atoms by spin exchange with optically pumped alkali-metal atoms. *Phys Rev A* 29: 3092–3110.
- Albert M, Cates G, Driehuys B, Happer W, Saam B, et al. (1994) Biological magnetic resonance imaging using laser-polarized ^{129}Xe . *Nature* 370: 199–201.
- Lowery TJ, Rubin SM, Ruiz EJ, Spence MM, Winsinger N, et al. (2003) Applications of laser-polarized (^{129}Xe) to biomolecular assays. *Magn Reson Imaging* 21: 1235–1239.
- Zhou X, Sun Y, Mazzanti M, Henninger N, Mansour J, et al. (2011) MRI of stroke using hyperpolarized ^{129}Xe . *NMR Bio* 24: 170–175.
- Schroder L, Lowery TJ, Hilty C, Wemmer DE, Pines A (2006) Molecular imaging using a targeted magnetic resonance hyperpolarized biosensor. *Science* 314: 446–449.
- Wolber J, Cherubini A, Leach MO, Bifone A (2000) Hyperpolarized ^{129}Xe NMR as a probe for blood oxygenation. *Magn Reson Med* 43: 491–496.
- Albert MS, Balamore D, Kacher DF, Venkatesh AK, Jolesz FA (2000) Hyperpolarized ^{129}Xe T_1 in oxygenated and deoxygenated blood. *NMR Biomed* 13: 407–414.
- Betz E (1972) Cerebral blood flow: Its measurement and regulation. *Physiol Rev* 52: 595–630.
- Gur D, Good WF, Wolfson SJ, Yonas H, Shabason L (1982) In vivo mapping of local cerebral blood flow by xenon-enhanced computed tomography. *Science* 215: 1267–1268.
- Swanson SD, Rosen MS, Agranoff BW, Coulter KP, Welsh RC, et al. (1997) Brain MRI with laser-polarized ^{129}Xe . *Magn Reson Med* 38: 695–698.
- Homi HM, Yokoo N, Ma D, Warner DS, Franks NP, et al. (2003) The neuroprotective effect of xenon administration during transient middle cerebral artery occlusion in mice. *Anesthesiology* 99: 876–881.
- Zhou X, Mazzanti M, Chen J, Tzeng Y, Mansour J, et al. (2008) Reinvestigating hyperpolarized ^{129}Xe longitudinal relaxation time in the rat brain with noise considerations. *NMR Biomed* 21: 217–225.
- Ruset IC, Ketel S, Hersman FW (2006) Optical Pumping System Design for Large Production of Hyperpolarized ^{129}Xe . *Phys Rev Lett* 96(5): 053002.
- Duhamel G, Choquet P, Grillon E, Lamalle L, Leviel JL, et al. (2001) Xenon-129 imaging and spectroscopy fo rat brain using arterial delivery of hyperpolarized xenon in a lipid emulsion. *Magn Reson Med* 46: 208–212.
- Oregioni A, Parizel N, de Sousa PL, Grucker D (2003) Fast measurement of relaxation times by steady-state free precession of ^{129}Xe in carrier agents for hyperpolarized noble gases. *Magn Reson Med* 49: 1028–1032.
- Ramirez MP, Sigaloff KC, Kubatina LV, Donahue MA, Venkatesh AK, et al. (2000) Physiological response of rats to delivery of helium and xenon: implications for hyperpolarized noble gas imaging. *NMR Biomed* 13: 253–264.
- Lowe AS, Barker GJ, Beech JS, Ireland MD, Williams SC (2008) A method for removing global effects in small-animal functional MRI. *NMR Biomed* 21: 53–58.
- Paxinos G, Watson C (2005) The rat brain in stereotaxic coordinates. San Diego: Academic Press.
- Maliszka KL, Docherty JC (2001) Capsaicin as a source for painful stimulation in functional MRI. *J Magn Reson Imaging* 14: 341–347.
- Bock C, Schmitz B, Kerskens CM, Gyngell ML, Hossmann KA, et al. (1998) Functional MRI of somatosensory activation in rat: effect of hypercapnic up-regulation on perfusion- and BOLD-imaging. *Magn Reson Med* 39: 457–461.
- Silva AC, Lee SP, Yang G, Iadecola C, Kim SG (1999) Simultaneous blood oxygenation level-dependent and cerebral blood flow functional magnetic resonance imaging during forepaw stimulation in the rat. *J Cereb Blood F Met* 19: 871–879.
- Mandeville JB, Marota JJ, Ayata C, Moskowitz MA, Weisskoff RM, et al. (1999) MRI measurement of the temporal evolution of relative CMRO₂ during rat forepaw stimulation. *Magn Reson Med* 42: 944–951.
- Tuor UI, Maliszka K, Foniok T, Papadimitropoulos R, Jarmasz M, et al. (2000) Functional magnetic resonance imaging in rats subjected to intense electrical and noxious chemical stimulation of the forepaw. *Pain* 87: 315–324.
- Liu ZM, Schmidt KF, Sicard KM, Duong TQ (2004) Imaging oxygen consumption in forepaw somatosensory stimulation in rats under isoflurane anesthesia. *Magn Reson Med* 52: 277–285.
- Ngai AC, Jolley MA, D'Ambrosio R, Meno JR, Winn HR (1999) Frequency-dependent changes in cerebral blood flow and evoked potentials during somatosensory stimulation in the rat. *Brain Res* 837: 221–228.
- Duong TQ, Silva AC, Lee SP, Kim SG (2000) Functional MRI of calcium-dependent synaptic activity: cross correlation with CBF and BOLD measurements. *Magn Reson Med* 43: 383–392.
- Governo R, Morris PG, Prior MJ, Marsden CA, Chapman V (2006) Capsaicin-evoked brain activation and central sensitization in anaesthetised rats: a functional magnetic resonance imaging study. *Pain* 126: 35–45.
- Yonas H, Jungreis C (1995) Xenon CT cerebral blood flow: past, present, and future. *AJNR Am J Neuroradiol* 16: 219–220.
- Venkatesh AK, Zhao L, Balamore D, Jolesz FA, Albert MS (2000) Evaluation of carrier agents for hyperpolarized xenon MRI. *NMR Biomed* 13: 245–252.
- Goodson BM, Song YQ, Taylor R, Schepkin V, Brennan KM, et al. (1997) In vivo NMR and MRI using injection delivery of laser-polarized xenon. *Proc Natl Acad Sci U S A* 94: 14725–14729.
- Driehuys B, Cates GD, Miron E, Sauer K, Walter DK, et al. (1996) High-volume production of laser-polarized ^{129}Xe . *Appl Phys Lett* 69: 1668–1670.
- Cullen SC, Gross EG (1951) The anesthetic properties of xenon in animals and human beings, with additional observations on krypton. *Science* 113: 580–582.
- Marks EC, Yonas H, Sanders MH, Love JT, Maxwell C, et al. (1992) Physiologic implications of adding small amounts of carbon dioxide to the gas mixture during inhalation of xenon. *Neuroradiology* 34: 297–300.
- Liotti M, Martin CC, Gao JH, Roby JW, Mayberg HS, et al. (1997) Xenon effects on regional cerebral blood flow assessed by ^{15}O -H₂O positron emission tomography: implications for hyperpolarized xenon MRI. *J Magn Reson Imaging* 7: 761–764.
- Laitio RM, Kaisti KK, Laangsjo JW, Aalto S, Salmi E, et al. (2007) Effects of xenon anesthesia on cerebral blood flow in humans: a positron emission tomography study. *Anesthesiology* 106: 1128–1133.
- Rex S, Schaefer W, Meyer P, Rossaint R, Boy C, et al. (2006) Setani K, Bull U, Baumert J. Positron emission tomography study of regional cerebral metabolism during general anesthesia with xenon in humans. *Anesthesiology* 105: 936–943.
- Duhamel G, Choquet P, Grillon E, Leviel JL, Decors M, et al. (2002) Global and regional cerebral blood flow measurements using NMR of injected hyperpolarized xenon-129. *Acad Radiol* 9 Supp 2: S498–S500.
- Nakamura K, Kondoh Y, Wakai A, Kershaw J, Wright D, et al. (2005) ^{129}Xe spectra from the heads of rats with and without ligation of the external carotid and pterygopalatine arteries. *Magn Reson Med* 53: 528–534.
- Kilian W, Seifert F, Rinneberg H (2004) Dynamic NMR spectroscopy of hyperpolarized (^{129}Xe) in human brain analyzed by an uptake model. *Magn Reson Med* 51: 843–847.
- Wilson GJ, Santyr GE, Anderson ME, DeLuca PMJ (1999) Longitudinal relaxation times of ^{129}Xe in rat tissue homogenates at 9.4 T. *Magn Reson Med* 41: 933–938.
- Zhou X, Graziani D, Pines A (2009) Hyperpolarized Xenon NMR and MRI Signal Amplification by Gas Extraction. *Proc Natl Acad Sci, USA* 106: 16903–16906.